

Radio-wave treatment of skin lesions in adolescent with TSC could enhance patient's cognitive strengths and improve the overall quality of life of both, the patient and her family



Miodrag MILOJEVIC
MD, PhD
Professor of Dermatology



Igor JEREMIC
MD, Specialist in Obstetrics and Gynecology
Licensed Radio-wave Surgery Instructor



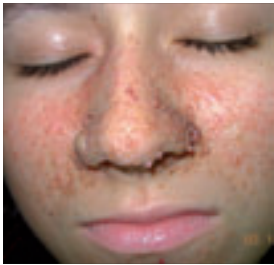

Angiofibroma with "rhinophyna" like nose



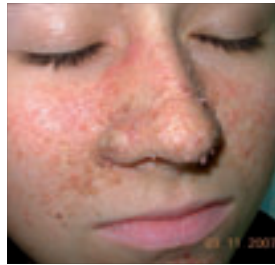

Angiofibroma with "rhinophyna" like nose



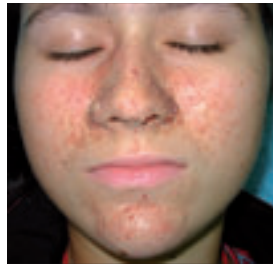

Angiofibroma with "rhinophyna" like nose



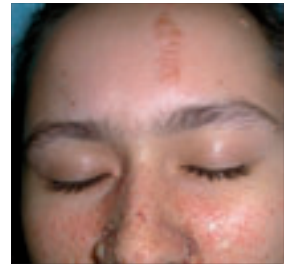

Chagrin patch of the forehead



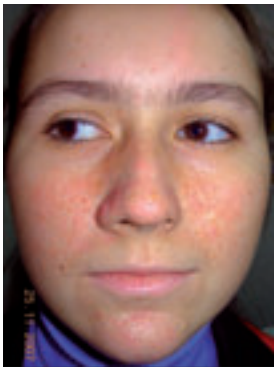

Three weeks after radio-surgery



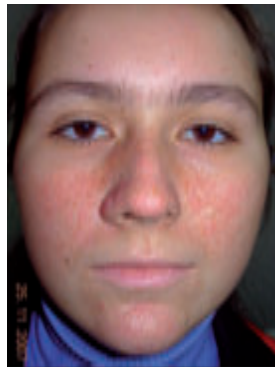

Three weeks after radio-surgery



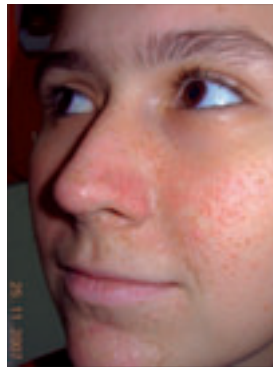

Three weeks after radio-surgery



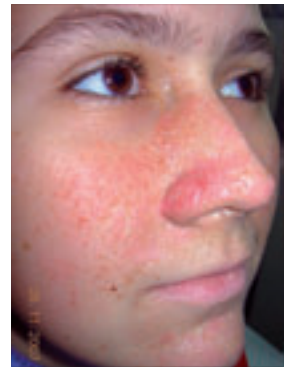

Three weeks after radio-surgery



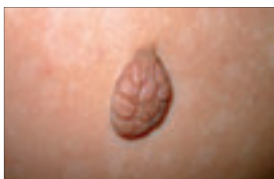

Soft fibromas



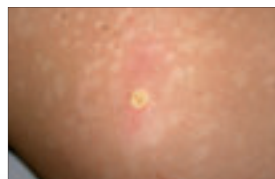

Ten seconds after radio-surgery



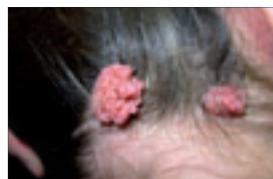

Soft fibromas



Ten seconds after radio-surgery